Anatomy of the Face – Fat Pads

Motor Innervation of the Face



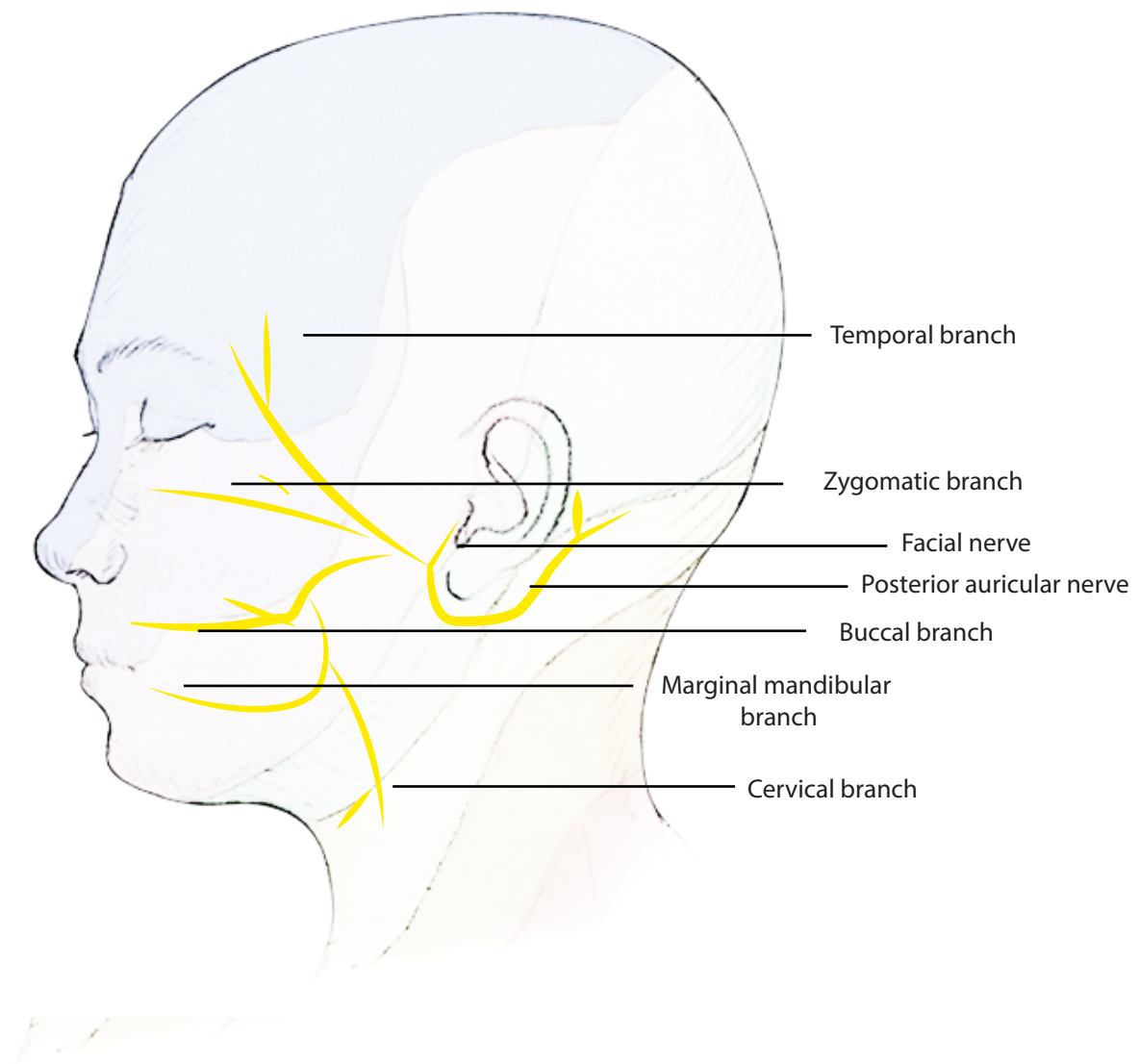

Sensory Innervation of the Face

